

A



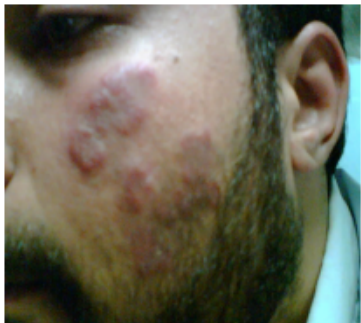

B



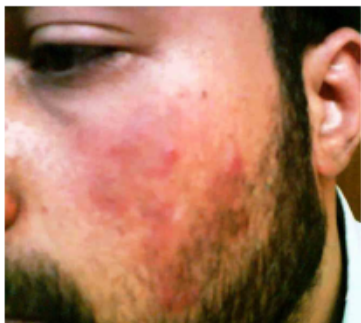

Figure 1 Erythematous plaques and nodules on left cheek (A) before and (B) after treatment
